



香港城市大學
City University of Hong Kong

專業 創新 胸懷全球
Professional · Creative
For The World

CityU Scholars

Hepatocutaneous syndrome in a Maltese, diagnosis, treatment and the value of CT in the diagnosis

Almendros, Angel; Sandy, Jeanine Rhoda; Kirberger, Robert M

Published in:

Veterinary Record Case Reports

Published: 01/12/2019

Document Version:

Final Published version, also known as Publisher's PDF, Publisher's Final version or Version of Record

License:

CC BY-NC

Publication record in CityU Scholars:

[Go to record](#)

Published version (DOI):

[10.1136/vetreccr-2019-000918](https://doi.org/10.1136/vetreccr-2019-000918)

Publication details:

Almendros, A., Sandy, J. R., & Kirberger, R. M. (2019). Hepatocutaneous syndrome in a Maltese, diagnosis, treatment and the value of CT in the diagnosis. *Veterinary Record Case Reports*, 7(4), Article 000918. Advance online publication. <https://doi.org/10.1136/vetreccr-2019-000918>

Citing this paper

Please note that where the full-text provided on CityU Scholars is the Post-print version (also known as Accepted Author Manuscript, Peer-reviewed or Author Final version), it may differ from the Final Published version. When citing, ensure that you check and use the publisher's definitive version for pagination and other details.

General rights

Copyright for the publications made accessible via the CityU Scholars portal is retained by the author(s) and/or other copyright owners and it is a condition of accessing these publications that users recognise and abide by the legal requirements associated with these rights. Users may not further distribute the material or use it for any profit-making activity or commercial gain.

Publisher permission

Permission for previously published items are in accordance with publisher's copyright policies sourced from the SHERPA RoMEO database. Links to full text versions (either Published or Post-print) are only available if corresponding publishers allow open access.

Take down policy

Contact lbscholars@cityu.edu.hk if you believe that this document breaches copyright and provide us with details. We will remove access to the work immediately and investigate your claim.



OPEN ACCESS

COMPANION OR PET ANIMALS

Hepatocutaneous syndrome in a Maltese, diagnosis, treatment and the value of CT in the diagnosis

Angel Almendros  ¹, Jeanine Rhoda Sandy,² Robert M Kirberger  ³¹Veterinary Medical Centre, City University of Hong Kong, Kowloon, Hong Kong²Veterinary Diagnostic Laboratory, City University of Hong Kong, Kowloon, Hong Kong³Department of Companion Animal Clinical Studies, University of Pretoria, Pretoria, South Africa**Correspondence to**Dr Angel Almendros;
afalm@cityuvmc.com.hk

Received 7 July 2019

Revised 28 September 2019

Accepted 14 November 2019

SUMMARY

A 10-year-old Maltese neutered female was presented for lip dermatitis and mild generalised pruritus. On examination, there were multiple lesions affecting the peri-oral and peri-nasal mucocutaneous junctions as well as distal limbs. Serum chemistry and a bile acids test were indicative of hepatocellular injury and hepatic dysfunction. Plasma amino acids were markedly depleted. Ultrasonography of the liver revealed a honeycombed appearance. A CT scan was performed to rule out a porto-vascular abnormality, hepatic or pancreatic neoplasia. Abnormalities in hepatic architecture are described in this confirmed case of hepatocutaneous syndrome (HCS) for the first time on CT. This is the first reported case of HCS in Hong Kong. The dog was treated with a high-quality protein diet and amino acids transfusions. Eleven months after presentation the dog was still alive with good control of clinical signs.

BACKGROUND

Hepatocutaneous syndrome (HCS) is an uncommon disease reported in dogs, cats and rhinoceros affecting the liver with secondary skin involvement and is associated with a poor prognosis.¹⁻⁵ Skin disease associated with malignant neoplasia affecting internal organs was first described in humans in 1942 and was termed necrolytic migratory erythema (NME).⁶ In veterinary medicine, a comparable syndrome was first described in 1986 in four diabetic dogs with clinical and histopathological features similar to those of NME and was referred to as canine diabetic dermatosis.⁷ Other terms interchangeably used for this syndrome are superficial necrolytic dermatitis (SND) and metabolic epidermal necrosis (MEN). HCS is used when concurrent hepatic disease is present, whereas SND and MEN describe the cutaneous disease.

Affected dogs are middle-aged and older. Although there is no clear gender predisposition, males have been reported in higher numbers by several authors.^{3 4 8 9} There is no known breed predisposition with reports including cross breeds and pure breeds such as terrier, collie, Maltese, German shepherd, Shetland sheepdog and Shih Tzu, where a heritable component has been speculated.^{3-5 9} Dogs present with distinctive skin lesions such as hyperkeratosis of the footpads, erythema, crusting, alopecia and erosions.^{3 4 8 10}

Although the exact pathogenesis is unknown, depletion of plasma amino acids, with or without glucagon elevation, is believed to be a predominant feature.^{3 5 9-13} Hyperglycaemia and insulin-dependent diabetes mellitus develop in the majority

of cases, often late in the course of the disease after hepatopathy and dermatopathy are evident.^{3 4 9}

Dermatohistopathological examination of cutaneous lesions is a distinctive 'red, white and blue' appearance that is due to eosinophilic parakeratotic hyperkeratosis, epidermal oedema and hyperplasia of basal epidermis.^{3 9 14}

As opposed to lesions seen in chronic hepatitis and cirrhosis, hepatic lesions in HCS are diffuse, non-inflammatory with degenerative vacuolar changes, causing parenchymal collapse and the typical appearance of proliferative nodular hepatopathy.⁹

Median survival time has been reported to be as low as 1.6 months from the time of diagnosis or up to 3 months from the time of development of skin lesions.^{8 10 15} An exceptionally prolonged 24-month survival was reported for a dog after amino acids and lipid intravenous infusion.¹⁶ Worse skin lesions carry a poorer prognosis with shorter survival times.⁵ Early diagnosis is paramount and sensitivity increases with a multimodal approach in which blood analysis, amino acids assessment,^{5 8} characteristic hepatic ultrasonography changes^{14 17} and histopathology,^{4 10 14 16 17} collectively support a final diagnosis.

The use of CT to diagnose abdominal pathology is rapidly increasing due to ever-increasing numbers of CT machines in academic institutions and large private veterinary hospitals. A CT scan is frequently performed in older dogs for a variety of reasons and liver pathology due to HCS could be an incidental or comorbid finding. Although the diagnosis could have been made by other means, a CT scan can still be performed to look for concurrent pathology prior to instigating expensive palliative treatment. To the authors' knowledge, there is only one HCS report where CT is briefly described in a dog with advanced hepatic cirrhosis as the underlying cause of the skin pathology.¹¹

We present the first report of HCS in Hong Kong and elaborate on the value of CT in confirming the diagnosis.

CASE PRESENTATION

A 10-year-old female neutered Maltese dog was presented at the primary care section of our Small Animal Teaching Hospital with suspected lip pyoderma and pruritus noticed 1 month before presentation, with waxing and waning episodes of lethargy but no other reported clinical dermatological or systemic signs. On physical examination, the dog had mild nasal, perioral, periocular and pedal erythema but no footpad hyperkeratosis.



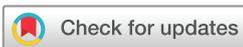

© British Veterinary Association 2019. Re-use permitted under CC BY-NC. No commercial re-use. Published by BMJ.

To cite: Almendros A, Sandy JR, Kirberger RM. *Vet Rec Case Rep* Published Online First: [please include Day Month Year]. doi:10.1136/vetreccr-2019-000918

Tests	Results*	Reference range*
L-Alanine	185	389±9
L-Arginine	45	102±3
L-Amino-n butyric acid	9	6±2
L-Asparagine	23	41±1
L-Aspartic acid	6	7±0.2
L-Citrulline	18	41±2
L-Cystine	4	46±1
L-Glutamic acid	59	24±1
L-Glutamine	93	495±9
Glycine	105	266±8
L-Histidine	92	71±2
3-Methyl-L-histidine	8	6±1
L-Isoleucine	64	51±1
L-Leucine	95	120±3
L-Lysine	104	131±5
L-Methionine	32	57±2
L-Ornithine	20	35±2
L-Phenylalanine	97	45±1
L-Proline	60	249±8
Hydroxy-L-proline	10	67±4
L-Serine	93	107±3
Taurine	58	77±2
L-Threonine	77	178±5
Tryptophan	88	60±2
L-Tyrosine	29	39±1
L-Valine	140	158±4

*All values in nmol/mL.

Superficial pyoderma was diagnosed with a cytological examination of the skin. A complete blood count and a serum chemistry profile revealed mild changes of microcytosis (MCV 60.3 fL, ref. 61–73), hypochromasia (MCH 20.0 pg, ref. 21.2–25.9), reticulocytosis (128.8 K/μL, ref. 10.0–110.0), elevated globulins (48 g/L, ref. 25–45), alkaline phosphatase (ALKP) (708 U/L, ref. 23–212) and moderately increased alanine aminotransferase

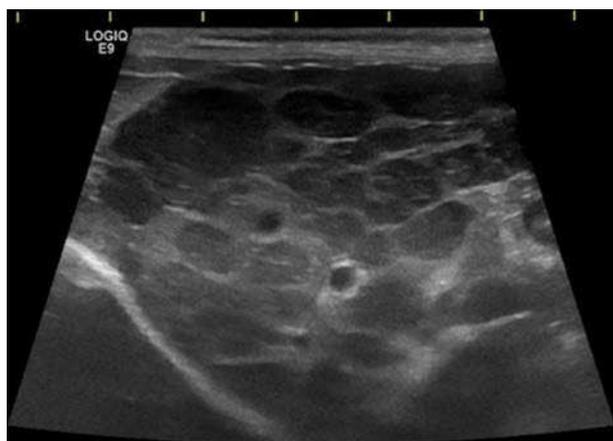

Figure 1 Transverse ultrasound image of the cranial abdomen illustrating hypoechoic liver nodules surrounded by more echogenic hepatic stroma giving a Swiss cheese-like appearance. The oblique hyperechoic line at the bottom left of the image is the diaphragm-lung interface and the central anechoic circle with echogenic wall is the portal vein.

(ALT) (745 U/L, ref. 10–125). Bile acids, by a SNAP in-house test, were elevated beyond the upper reference limit both preprandially and postprandially (>30 μmol/L, ref. <25) and blood was sent to a laboratory to confirm these findings. A urine analysis showed bilirubinuria (2+, ref. negative to 1+) and urobilinogenuria (3+, ref. negative to 1+) with a urine specific gravity of 1.030. A preliminary abdominal ultrasound revealed a normal sized liver with a very irregular reticular architecture. Symptomatic treatment for the skin lesions and the hepatic pathology was started, and a revisit appointment was scheduled.

INVESTIGATIONS

A week after the initial presentation the dog was admitted for further investigation. Results from the bile acids stimulation test collected previously were confirmatory of hepatic dysfunction (postprandial 137.5 μmol/L, ref. 0.0–73.4 μmol/L). Follow-up liver function tests revealed normal plasma ammonia (NH₃ –11 μmol/L, ref. 0–98) and decreased enzyme values (ALKP 239 U/L, ALT 235 U/L). Clotting times prior to the liver fine-needle aspirate (FNA) were within normal limits (activated partial thromboplastin time 89 s, ref. 72–102, prothrombin time 17 s, ref. 11–17). A complete plasma amino acid analysis showed decreased values in 19 out of 26 amino acids (table 1).

Left and right lateral and dorsoventral thoraco-abdominal radiographs were unremarkable with the liver of normal size.

Abdominal ultrasonography revealed pathology limited to a normal sized liver with irregular borders. A diffuse nodular pattern was evident caused by variably sized round to oval relatively hypoechoic regions, 5–13 mm in diameter, of apparently normal liver tissue. The nodules were surrounded by a network of thin relatively hyperechoic strands, the echogenicity of which was less than the portal vessel walls. This pattern was typical of the honeycomb or Swiss cheese-like pattern, previously reported as pathognomonic for HCS (figure 1).^{14 17}

FNAs were taken of the liver and cytology revealed evidence of hyperplasia with bilayered hepatic plates, and a small proportion of hepatocytes exhibited a minimal vacuolar change in the periphery of the cell.

A helical whole-body CT (General Electric 16 slice Brivo CT385, GE Healthcare, Waukesha, USA) was performed under general anaesthesia. Mediastinal window images were acquired (window width 400; window level 40) with a slice thickness of 1.25 mm. Survey and three post-contrast administration series were acquired. Iopamidol 300 mg I/ml (Omnipaque, GE Healthcare) was given intravenously by manual injection at 2 mL/kg followed by scans at 17 s (hepatic arterial phase), 43 s (hepatic portal phase) and at 3 min (perfusion phase) after completion of the injection. Survey CT showed normo-attenuating hepatic tissues (mean Hounsfield units (HU) 70) with nodules, up to 8 mm in diameter, obviously bulging from the margins (figures 2A and 3A). The arterial phase showed somewhat indistinct and distorted arborised hepatic arteries and pulmonary veins (figures 2B and 3B). The portal venous phase had multiple hyperattenuating hepatic nodules, with a mean HU of 170, separated from each other by hypoattenuating internodular stroma (figures 2C and 3C). During the perfusion phase, the internodular stroma became hyperattenuating with relatively hypoattenuating nodules but still with a mean HU of 150 (figures 2D and 3D). Mild gall bladder oedema was seen on the post-contrast images. Changes were believed to be compatible with HCS by the consultant radiologist (RMK).

Histopathology of the liver and representative skin lesions was suggested but the client declined. The dog was scheduled for

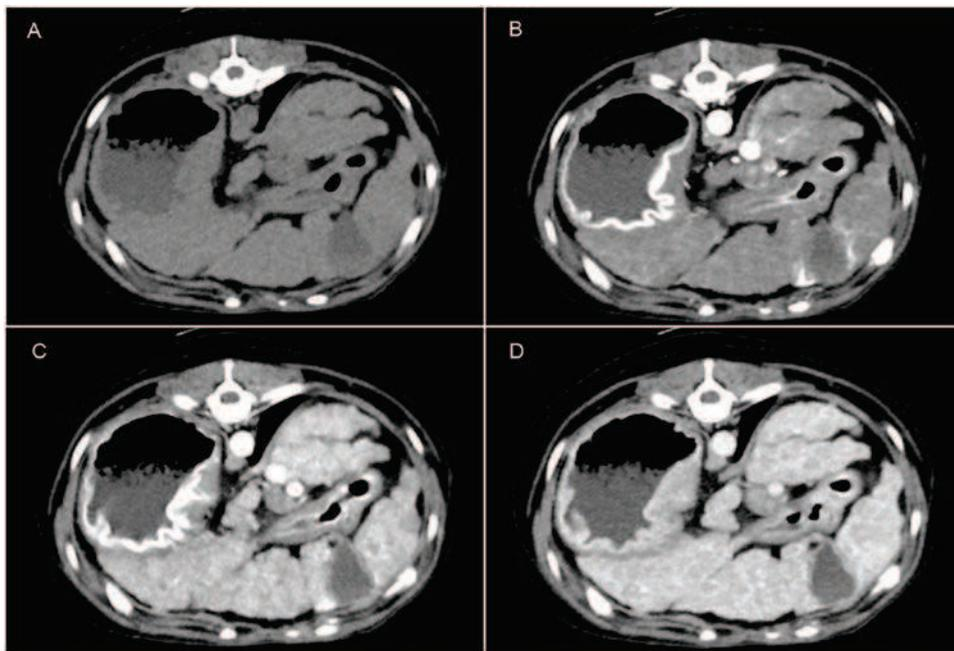

Figure 2 Transverse hepatic CT images of the mid-liver in a mediastinal window (WW400; WL 40). The gastric fundus is on the left and the hypoattenuating structure on the bottom right is the gallbladder, (A) survey (B) arterial phase (C) portal-venous phase and (D) perfusion phase. See text for detailed description. The left is on the left of the images.

an amino acids transfusion 2 weeks later and the client agreed to central catheterisation and skin biopsy sampling at this time. Skin biopsies were collected from lesions on the nasal planum and footpads for confirmation of suspected HCS. Haired skin revealed classic ‘red, white and blue’ changes of HCS/SND (figures 4 and 5). The red corresponded to marked surface parakeratosis. The white matched the minimal to marked spongiosis/intracytoplasmic oedema of the stratum spinosum layer, with occasional clefts at this level, filled with serum or blood, with

separation of overlying epidermis producing erosions in some areas. Occasional to rare individually necrotic keratinocytes within basal and suprabasilar levels were seen, rarely accompanied by small lymphocytes. The blue was due to marked basal epidermal hyperplasia. The superficial dermis exhibited patchy, mild, perivascular lymphocyte-rich inflammation.

A second hepatic function test was performed 3 months after the initial diagnosis, which generated normal results (postprandial 55.1 $\mu\text{mol/L}$, ref. 0.0–73.4). An initial insulin test was not

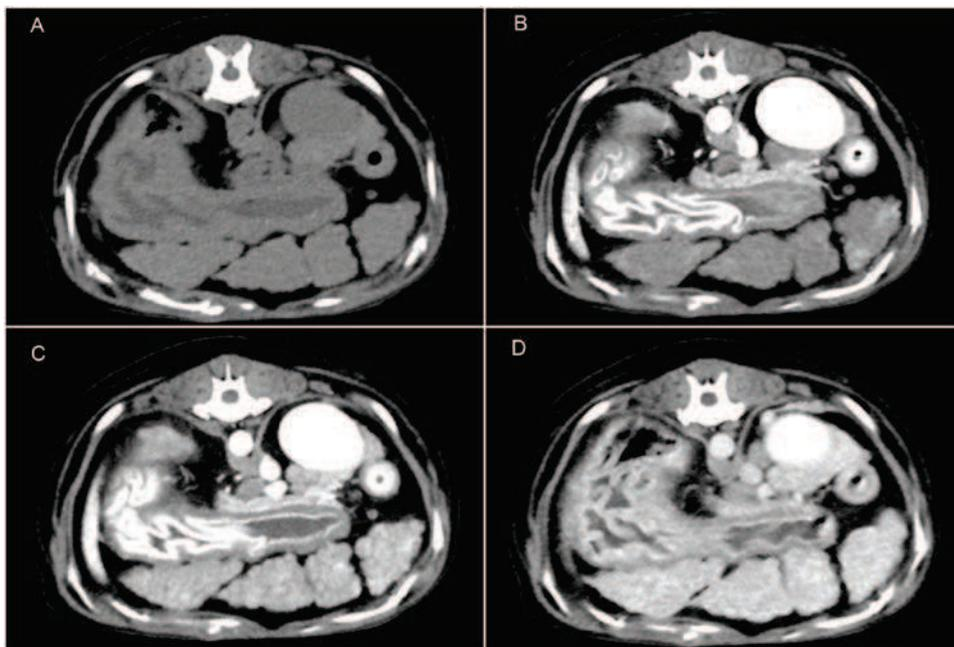

Figure 3 Transverse hepatic CT images of the caudal liver showing the lobes ventrally in a mediastinal window (WW400; WL 40). The gastric fundus is on the left and right kidney at the top right of the images, (A) survey (B) arterial phase (C) portal-venous phase and (D) perfusion phase. See text for detailed description. The left is on the left of the images.

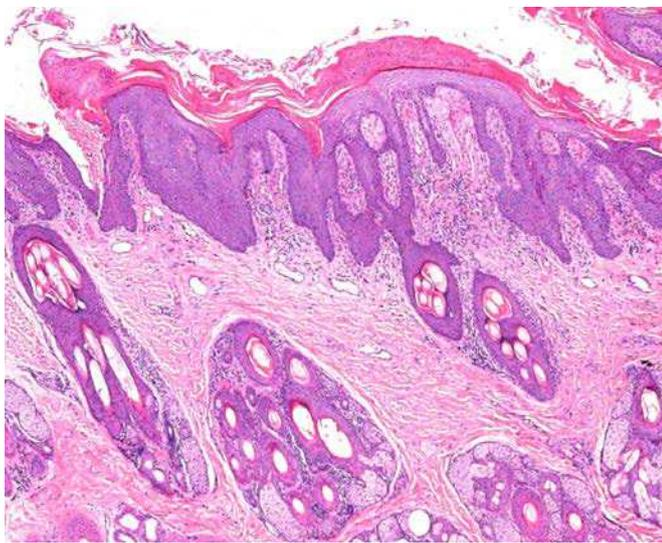

Figure 4 Skin from foot pads at margin of haired skin and pad. H and E. X four objective.

performed as glucose was normal and the dermatopathy was not attributed to pancreatic disease. Four months after initial diagnosis, the patient converted to diabetes mellitus with markedly elevated blood glucose (>25 mmol/L, ref. 3.89–7.95) and glucosuria (+3, ref. –ve) without clinical signs of secondary disease. A fructosamine test confirmed prolonged hyperglycaemia over the previous 2 weeks (842 µmol/L, ref. 222–348). Insulin was tested a month later after treatment with exogenous porcine insulin (Caninsulin, MSD Animal Health) had been started. Exogenous insulin was withheld for 36 hours before testing not to interfere with the results (0.55mIU/L, ref. 20–25). The result generated was confirmatory for diabetes mellitus.

DIFFERENTIAL DIAGNOSIS

Initially presenting mild skin and pedal lesions could have been easily interpreted as allergic dermatitis and pyoderma, both very common in the canine population of Hong Kong where a warm and humid climate prevails much of the year. More severe dermatopathies such as a mild form of zinc dermatosis or autoimmune

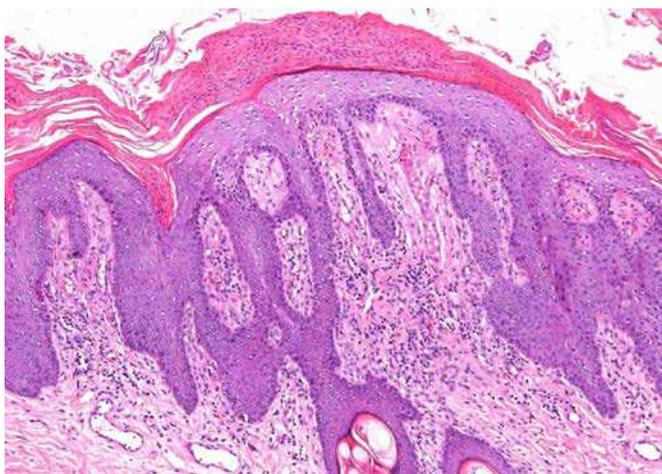

Figure 5 ‘Red, white and blue’ tissue change; parakeratotic hyperkeratosis (red), spongiosis of stratum spinosum (white) and basal epidermal hyperplasia (blue). Superficial dermis has mild, perivascular, lymphocyte-rich inflammation. H and E. X 10 objective.

disease such as pemphigoid complex remained less likely differentials. The partial clinical response to anti-pruritic therapy, oral and topical antibacterials suggested an additional aetiology was present. Treatment with corticosteroids was considered contraindicated due to underlying hepatic disease.

The mild-to-moderate hepatic enzymes elevation suggested hepatitis, hyperadrenocorticism, corticosteroid administration and hepatic neoplasia as differential diagnoses. Hyperadrenocorticism predominantly causes an increase in ALKP and is a common potential cause of elevated liver enzymes in geriatric patients. Hyperadrenocorticism was improbable however, as adrenal glands were normal on imaging, urine was concentrated and no proteinuria or hypertension had been reported. There was no recent history of drug administration such as anticonvulsants or corticosteroids and no knowledge of exposure to mycotoxins, making iatrogenic hepatopathy or toxicity unlikely. Cholestasis is frequently associated with elevated ALKP and can be caused by intrahepatic or extrahepatic biliary obstructive conditions such as cholecystitis, cholangiohepatitis, gallbladder mucocele, cholelithiasis and hepatobiliary, pancreatic or gastrointestinal neoplasia; however, elevated bilirubin was not present in this case, and therefore obstructive cholestasis was unlikely.

Differential diagnoses for the elevated bile acids stimulation test results included an acquired portosystemic shunt, chronic advanced hepatitis, hepatic fibrosis and cirrhosis. A second bile acids stimulation test result was normal 3 months after initial diagnosis and made the previous suspicion of liver dysfunction a probable secondary condition (suggesting liver dysfunction had recovered). Furthermore, other markers for liver dysfunction such as blood ammonia, albumin, total plasma protein, blood urea nitrogen and blood glucose did not support hepatic insufficiency/liver failure.

Liver imaging findings reported a normal liver size and no evidence of a portovascular anomaly. Hepatic or pancreatic neoplasia, including a glucagonoma, were important differentials as the latter has been closely associated with SND and could have been responsible for most of the clinical signs and laboratory findings,^{18 19} however, no masses were found and the liver FNA failed to reveal neoplastic cells. The typical honeycomb ultrasonographic appearance of the liver was unique and consistent with HCS and has not been reported in any other types of liver disease or pancreatic neoplasia.^{14 17}

The late findings of hyperglycaemia and glucosuria could have been of secondary origin, caused by pancreatitis but no gastrointestinal signs were reported and hyperfructosaminaemia and hypoinsulinaemia confirmed the conversion of the patient with HCS to diabetes mellitus.

TREATMENT

A topical diluted iodine solution 1:10 (Betadine, Mundipharma) was initially prescribed for the treatment of the skin lesions. Antibiotic oral therapy, amoxicillin/clavulanic acid (12.5 mg/kg PO q12h, Clavulox, Pfizer), was prescribed for 2 weeks to treat a suspected secondary bacterial infection pending definitive diagnosis. A JAK enzyme inhibitor, oclacitinib (0.4 mg/kg PO q 12 hours, Apoquel, Zoetis) was also prescribed at initial presentation for 2 weeks to control pruritus and was continued as a long-term therapy at a maintenance dose (0.4 mg/kg PO q24h) due to the good response reported by the client.

The treatment approach for the suspected hepatopathy and possible hepatic dysfunction included a controlled high-quality protein diet with increased antioxidants and reduced copper content (Hepatic diet, Royal Canin). Additional treatment

included S-adenosylmethionine (20 mg/kg PO q24h, Denosyl, Nutramax) and ursodeoxycholic acid (10 mg/kg PO q24h, Ursosan, PRO.MED.CS), both prescribed at the first visit and continued to date for glutathione supplementation and antioxidant protection and for cytoprotective and immunomodulatory effects, respectively.

Amino acids transfusion at a concentration of 8% (Amino-plasmal B 8% solution, Braun) was given at 25 mL/kg over an 8-hour infusion via central catheterisation every 10–14 days for five consecutive treatments. Following histological diagnosis of HCS continuation of amino acids transfusion was justified, with maintenance hepatic diet and the addition of egg yolks (one egg yolk/5 kg q24h), omega-3 fatty acids (80 mg/kg PO q24h, Omega 3,6,9, VetriScience) and Vitamin E supplementation (5 mg/kg q24h, Evion, Merck) all of which have been continued to date as part of the dermatological and hepatic management.

Porcine insulin lente (0.5–1 IU/kg SC q12h, Caninsulin, MSD Animal Health) was added 4 months after initial diagnosis when the patient converted to diabetes mellitus and has been adjusted accordingly for control of glycaemia.

OUTCOME AND FOLLOW-UP

After the initial treatment with oral antibiotics, anti-allergics and topical antibacterial the skin showed moderate partial improvement. Oclacitinib has been continued long term and successfully controlled pruritus. Further improvement of skin lesions followed the first amino acids infusion 1 month after initial presentation, with less erythema and decreased pruritus. The owner reported the dog's demeanour had improved after the infusion of the amino acids so the infusion therapy was given every 2 weeks for an additional four treatments. As expected the liver lesions did not show any ultrasonographic improvement but the patient remained stable during recheck visits for the 2 weekly intravenous infusions. Serum chemistry parameters showed mild improvement after sequential assessment post-treatment. Twelve weeks after the initial diagnosis of HCS, the patient was still clinically stable with well-controlled skin lesions and not reported signs of systemic disease such as hepatic encephalopathy. At that time, amino acids infusions were discontinued at the client's request, as the client wanted to monitor the dog's progress at home. The client expressed money and welfare concerns regarding further treatment since it involved sedation and central catheterisation for the administration of therapy.

A month after the last infusion, the skin lesions had not progressed and the patient's demeanour remained bright and active but then the patient converted to diabetes mellitus. Insulin therapy was started and better control of blood glucose was achieved.

DISCUSSION

This case report describes the diagnosis and the management of HCS syndrome in a 10-year-old Maltese dog, highlighting the usefulness of triple phase abdominal CT angiography. HCS has been already reported in Maltese dogs in previous studies.^{5 8} Typical skin lesions in HCS include hyperkeratosis of the pads, erythema and crusting of mucocutaneous junctions in nasal, perineum, perivulvar and perianal regions, as well as skin lesions on muzzle, scrotum, distal limbs, hocks and elbows.^{3 5 11 14 19} Footpad hyperkeratosis was reported in up to 91% of dogs in one study,³ but in our report, the pads were macroscopically unremarkable with interdigital erythema and focal dermatitis as the only clinical feature. The skin lesions observed at

presentation in the current case were milder than those typically described by other authors, conceivably associated with a more advanced stage of disease. Milder clinical signs were also observed in our case report, with waxing and waning hyporexia, intermittent lethargy and pruritus. In contrast, more severe signs such as anorexia, weight loss, lethargy, lameness and ambulatory pain are commonly reported in dogs suffering from advanced stages of this syndrome.³ With the milder signs observed in this case study, the diagnosis of HCS could easily have been missed if further diagnostics had not been carried out.

Microcytosis without anaemia or hypohemoglobinaemia was present. Microcytosis is commonly associated with iron deficiency, portosystemic shunting or vitamin B6 (pyridoxine) deficiency, but not with anaemia of chronic disease.⁴ In the present report, portosystemic shunting was ruled out based on CT angiography and on a second bile acids stimulation test, but iron or pyridoxine deficiencies were not investigated. Serum chemistry abnormalities were also consistent with previous HCS studies where ALKP has been reported to be consistently elevated and there is seldom elevation of total bilirubin.^{3 4 9} It is speculated that the cause of elevated ALKP is from induction due to skin lesions with acute phase inflammatory response or due to chronic illness-related glucocorticoid isoforms.⁴

Hepatopathy has been reported as the most frequent cause of HCS in dogs and its association with a functional glucagonoma has rarely been proven, as opposed to what is observed in humans.^{6 12 14 19} The pathophysiology involves amino acid depletion necessary for collagen synthesis required for tissue trauma repair. The reason for this amino acid deficiency is unclear and hyperglucagonaemia has been inconsistent in cases of HCS.^{4 5} Glucagon was not tested in our dog due to the lack of agreement in current literature and the unlikely presence of a glucagonoma as per our ultrasound and CT imaging. It is possible in this case that glucagon was elevated without a glucagonoma since increased glucagon could be associated with hepatopathy and altered hepatic catabolism.⁵ A complete plasma amino acids analysis confirmed a decrease in 73% of all the assessed amino acids in this study. Our results were in agreement with previous studies that reported depletion of amino acids specifically involved in the urea cycle (arginine and ornithine), glutathione synthesis (glutamine, glycine and cysteine) and collagen synthesis (proline and hydroxyproline).⁵ A number of plasma amino acids (L-a-Amino-butyric acid, phenylalanine and 3-methylhistidine) have been reported to be increased in other studies,⁵ as was the case in our patient.

Radiography is not an essential diagnostic tool for HCS but is important to rule out concomitant pathology that could affect how to proceed with case management.

Abdominal ultrasonography as a useful diagnostic aid was first described in 1994,²⁰ followed up with comprehensive reports in 1995 and 1996.^{14 17} The ultrasonographic findings correlated with histopathology findings from confirmed cases, which proved hypoechoic nodules to be normal or slightly regenerated liver remnants and the echogenic strands to be remnant fat-laden degenerate hepatocytes and condensation of pre-existing reticulin stroma.^{14 17} Operator expertise plays a role in observing the slightly nodular appearance of the liver contour. The latter is much easier to see if ascites is present in which case the nodular appearance would be highlighted by the surrounding anechoic fluid. Liver pathology implicated in HCS includes hepatic cirrhosis and phenobarbitone toxicity.¹⁰ Ascites has never been described in the classic HCS cases. If a small hyperechoic liver is seen in the presence of ascites, then liver cirrhosis must be a consideration. HCS secondary to phenobarbitone hepatotoxicity

did not have classical honeycomb or Swiss cheese-like appearance but rather diffusely increased echogenicity, often with ascites. These dogs had changes compatible with cirrhosis and fibrosis on histopathology.¹⁰

Liver cytology in the current case indicated hepatocellular hyperplasia was present, as large pieces of hepatic parenchyma were aspirated allowing bilayered hepatic plates to be seen. The vacuolar change was minimal, which is consistent with the mild hepatopathy present. Histology would have been more useful in this case, as cytology is limited in terms of being able to accurately assess hepatic architecture.

Triple-phase CT angiography has become a mainstay imaging procedure in the diagnosis of many abdominal disorders to distinguish a variety of neoplastic conditions and vascular anomalies, particularly within the liver.^{21–27} The liver has a dual blood supply, the hepatic artery and the portal vein with the latter supplying the bulk of the blood flow and oxygenation of the liver parenchyma. In the unanaesthetised dog, the portal vein contributes about 80% of the hepatic blood flow, whereas in man during abdominal surgery portal vein contribution was about 74%.^{28,29} The hepatic artery primarily nourishes the liver framework, vessel walls and biliary system, whereas the portal vein predominantly nourishes the hepatocytes. This is put to good effect by imaging the varying blood flow phases. In HCS non-contrast enhanced CT images, no internal liver structures can be distinguished except for the hypoattenuating hepatic veins and gall bladder. However, on careful scrutiny, the peripheral nodular appearance can be seen. The hepatic arterial phase, imaged before any contrast reaches the portal system, allows visibility of some intrahepatic arteries and veins with no further distinction of other tissues due to the small volume the artery contributes to hepatic flow. The portal venous phase allows contrast enhancement of normal liver tissue and thus allowing the hepatic nodular pattern to be seen relative to the underperfused collapsed hepatic stroma. In the perfusion phase, the stroma is relatively hyperperfused to the normal hepatic tissues, which now only receives a low concentration of contrast via the portal vein, thus allowing greater visibility of the stroma.

Distinguishing CT findings in dogs with cirrhosis and HCS may not be easy and no detailed literature could be found on cirrhosis CT studies. Cirrhosis usually has a smaller liver with extensive fibrosis and when presented clinically, often has ascites present. One CT study in a dog with HCS as a result of hepatic cirrhosis is described but unfortunately lacks descriptions of the CT procedures and no triple phase angiography was performed.¹¹

Skin histopathology greatly aided the final diagnosis of HCS in this patient, as the 'red, white and blue' pattern of epidermal changes is virtually pathognomonic for this condition. Histopathology also effectively ruled out pyoderma or allergic skin disease as the cause of the non-specific skin lesions observed clinically. Appropriate therapy could then be implemented, with the cessation of antibiotics and control of pruritus introduced.

Early diagnosis and appropriate treatment are paramount to prevent further deterioration of skin lesions and avoid hepatic failure, which eventually leads to euthanasia. Approximately 87% of dogs suffering from this syndrome are reported to die or be euthanised.³ Supportive treatments, such as antibiotic therapy, analgesia, liver supplements and diet correction, have all been part of therapeutic protocols for HCS. Amino acid infusions 2 weeks apart were included as part of the treatment with a positive response, improving demeanour and skin lesions. Administration of hyperosmolar amino acids containing fluids as was used in this case is preferably administered via central

catheters to avoid the likelihood of thrombophlebitis, oedema and cellulitis.³ Other potential adverse effects to amino acids infusions include the occurrence of thromboembolism, catheter dislodgement, haemorrhage and hepatic encephalopathy. Additionally, there is a significant financial cost intrinsic to the treatment with hospitalisation for at least 8–10 hours and the need for repeat sedation. These were factors that influenced the decision of the client to discontinue treatment after five infusions over a 10-week period. A potential way to circumvent some of the risks is administering a lower concentration infusion readily available (Procalamine 3%, B. Braun), which could be used safely in peripheral vessels, but the volume needed and the administration time to give a similar dosage would be affected by its lower concentration, casting doubts on the benefits of its use. Another alternative would have included the addition of intravenous lipids together with amino acids infusion, which allowed an increase between treatment intervals, from 2 to 6 weeks, and was a successful combination to manage HCS for 24 months in one case study.¹⁶ Excess of dietary protein intake or amino acids infusions could lead to hepatic encephalopathy when the liver function is compromised. Liver function was adequate in our dog and she tolerated the administered treatment well. High-quality moderate content protein was elected as a suitable diet, with the addition of egg yolks after discontinuation of amino acids infusions.

The severity of skin lesions appears to be a negative prognostic indicator in reported cases. Longest survival times have been recorded for dogs without cutaneous lesions or with less aggressive clinical signs.⁴ The skin lesions were milder at the time of presentation in this case study, which supports the slow or non-progressive nature of the disease. A positive response to our therapeutic protocol resulted in improved skin lesions, which improves overall patient quality of life which remained good at the time of article submission, 46 weeks after admission.

HCS remains a perplexing disease with challenging diagnostics and therapeutics that carries a poor prognosis. However, the early diagnosis will facilitate management and an improvement in the quality of life and survival time. The addition of advanced diagnostic imaging such as CT can be both supportive for the diagnosis of HCS as well as valuable for ruling out other concurrent pathologies such as neoplasia or a portovascular anomaly. Nonetheless, the authors acknowledge the need for further studies to corroborate the CT features described in this paper

Learning points

- ▶ Hepatocutaneous syndrome (HCS) generally affects smaller dogs of middle age, and although typical severe skin lesions often reported, the skin may not always be severely affected.
- ▶ The ultrasonographic liver honeycomb or Swiss cheese appearance with the appropriate clinical signs can be pathognomonic for the disease.
- ▶ Early diagnosis may positively impact the prognosis if treatment is started promptly.
- ▶ Treatment with amino acids infusion and higher quantity and quality protein has been beneficial and has improved lesions and quality of life.
- ▶ CT can both help ruling out other potential diseases such as neoplastic or portovascular disease and support the diagnosis of HCS.

Contributors AA was in charge of the clinical case, its diagnostics and treatment and wrote up the case. JRS performed the cytology and histopathology interpretation

and wrote the descriptions of those sections. RMK performed the imaging interpretation and assisted substantially in writing the report. All authors reviewed the final version of this manuscript.

Funding The authors have not declared a specific grant for this research from any funding agency in the public, commercial or not-for-profit sectors.

Competing interests None declared.

Provenance and peer review Not commissioned; externally peer reviewed.

Data availability statement Data are available upon request.

Open access This is an open access article distributed in accordance with the Creative Commons Attribution Non Commercial (CC BY-NC 4.0) license, which permits others to distribute, remix, adapt, build upon this work non-commercially, and license their derivative works on different terms, provided the original work is properly cited, an indication of whether changes were made, and the use is non-commercial. See: <http://creativecommons.org/licenses/by-nc/4.0/>.

ORCID iDs

Angel Almendros <http://orcid.org/0000-0002-2441-7850>
Robert M Kirberger <https://orcid.org/0000-0002-7343-3005>

REFERENCES

- 1 Munson L, Koehler JW, Wilkinson JE, *et al.* Vesicular and ulcerative dermatopathy resembling superficial necrolytic dermatitis in captive black rhinoceroses (*Diceros bicornis*). *Vet Pathol* 1998;35:31–42.
- 2 Patel A, Whitbread TJ, McNeil PE. A case of metabolic epidermal necrosis in a cat. *Vet Dermatol* 1996;7:221–5.
- 3 Byrne KP. Metabolic epidermal Necrosis-Hepatocutaneous syndrome. *Vet Clin North Am Small Anim Pract* 1999;29:1337–55.
- 4 Hall-Fonte DL, Center SA, McDonough SP, *et al.* Hepatocutaneous syndrome in Shih Tzus: 31 cases (1996-2014). *J Am Vet Med Assoc* 2016;248:802–13.
- 5 Loftus JP, Center SA, Lucy JM, *et al.* Characterization of aminoaciduria and hypoaminoacidemia in dogs with hepatocutaneous syndrome. *Am J Vet Res* 2017;78:735–44.
- 6 Becker SW, Kahn D, Rothman S. Cutaneous manifestations of internal malignant tumors. *Arch Dermatol* 1942;45:1069–80.
- 7 Walton D, Center S, Scott D, *et al.* Ulcerative dermatosis associated with diabetes mellitus in the dog: a report of four cases. *J Am Anim Hosp Assoc* 1986;22:79–88.
- 8 Outerbridge CA, Marks SL, Rogers QR. Plasma amino acid concentrations in 36 dogs with histologically confirmed superficial necrolytic dermatitis. *Vet Dermatol* 2002;13:177–86.
- 9 Gross TL, Song MD, Havel PJ, *et al.* Superficial necrolytic dermatitis (necrolytic migratory erythema) in dogs. *Vet Pathol* 1993;30:75–81.
- 10 March PA, Hillier A, Weisbrode SE, *et al.* Superficial necrolytic dermatitis in 11 dogs with a history of phenobarbital administration (1995-2002). *J Vet Intern Med* 2004;18:65–74.
- 11 Tufenk D, Olivry T. Necrolytic migratory erythema in a dog. *Ankara Üniv Vet Fak Derg* 2016;63:83–8.
- 12 Torres S, Johnson K, McKeever P, *et al.* Superficial necrolytic dermatitis and a pancreatic endocrine tumour in a dog. *J Small Anim Pract* 1997;38:246–50.
- 13 Kasper CS, McMurry K. Necrolytic migratory erythema without glucagonoma versus canine superficial necrolytic dermatitis: is hepatic impairment a clue to pathogenesis? *J Am Acad Dermatol* 1991;25:534–41.
- 14 Jacobson LS, Kirberger RM, Nesbit JW. Hepatic ultrasonography and pathological findings in dogs with hepatocutaneous syndrome: new concepts. *J Vet Intern Med* 1995;9:399–404.
- 15 Miller Jr W, Scott D, Buerger R, *et al.* Necrolytic migratory erythema in dogs: a hepatocutaneous syndrome. *J Am Anim Hosp Assoc* 1990;26:573–81.
- 16 Bach JF, Glasser SA. A case of necrolytic migratory erythema managed for 24 months with intravenous amino acid and lipid infusions. *Can Vet J* 2013;54:873–5.
- 17 Nyland TG, Barthez PY, Ortega TM, *et al.* Hepatic ultrasonographic and pathologic findings in dogs with canine superficial necrolytic dermatitis. *Vet Radiol Ultrasound* 1996;37:200–5.
- 18 Oberkirchner U, Linder KE, Zadrozny L, *et al.* Successful treatment of canine necrolytic migratory erythema (superficial necrolytic dermatitis) due to metastatic glucagonoma with octreotide. *Vet Dermatol* 2010;21:510–6.
- 19 Cerundolo R, McEvoy F, McNeil PE, *et al.* Ultrasonographic detection of a pancreatic glucagon-secreting multihormonal islet cell tumour in a Dachshund with metabolic epidermal necrosis. *Vet Rec* 1999;145:662–6.
- 20 Kirberger RM, Jacobson LS, Nesbit J. Ultrasonographic changes in canine hepatocutaneous syndrome. Proceedings 10th International veterinary radiology association. Philadelphia, PA. *Vet Radiol Ultrasound* 1994;35.
- 21 Cáceres AV, Zwingenberger AL, Hardam E, *et al.* Helical computed tomographic angiography of the normal canine pancreas. *Vet Radiol Ultrasound* 2006;47:270–8.
- 22 Zwingenberger AL, McLear RC, Weisse C. Diagnosis of arterioportal fistulae in four dogs using computed tomographic angiography. *Vet Radiol Ultrasound* 2005;46:472–7.
- 23 Zwingenberger AL, Schwarz T. Dual-Phase CT angiography of the normal canine portal and hepatic vasculature. *Vet Radiol Ultrasound* 2004;45:117–24.
- 24 Zwingenberger AL, Schwarz T, Saunders HM. Helical computed tomographic angiography of canine portosystemic shunts. *Vet Radiol Ultrasound* 2005;46:27–32.
- 25 Taniura T, Marukawa K, Yamada K, *et al.* Differential diagnosis of hepatic tumor-like lesions in dog by using dynamic CT scanning. *Hiroshima J Med Sci* 2009;58:17–24.
- 26 Winter MD, Kinney LM, Kleine LJ. Three-Dimensional helical computed tomographic angiography of the liver in five dogs. *Vet Radiol Ultrasound* 2005;46:494–9.
- 27 Fukushima K, Kanemoto H, Ohno K, *et al.* Ct characteristics of primary hepatic mass lesions in dogs. *Vet Radiol Ultrasound* 2012;53:n/a–7.
- 28 Markowitz J, Rappaport A, Scott AC. The function of the hepatic artery in the dog. *Am J Dig Dis* 1949;16:344–8.
- 29 Schenk Jr WG, McDonald JC, McDonald K, *et al.* Direct measurement of hepatic blood flow in surgical patients: with related observations on hepatic flow dynamics in experimental animals. *Ann Surg* 1962;156.

Copyright 2019 British Veterinary Association. All rights reserved. For permission to reuse any of this content visit <http://www.bmj.com/company/products-services/rights-and-licensing/permissions/>
Veterinary Record Case Reports subscribers may re-use this article for personal use and teaching without any further permission.

Subscribe to Vet Record Case Reports and you can:

- ▶ Submit as many cases as you like
- ▶ Enjoy fast sympathetic peer review and rapid publication of accepted articles
- ▶ Access all the published articles
- ▶ Re-use any of the published material for personal use and teaching without further permission

For information on Institutional Fellowships contact consortiasales@bmjgroup.com

Visit vetrecordcasereports.bvpublications.com for more articles like this and to become a subscriber